

# International Journal of Research and Reports in Dentistry

5(4): 19-24, 2022; Article no.IJRRD.85864

# Clinicopathological Spectrum of Glandular Odontogenic Cyst - Report of Three Cases

Mandale Mandakini <sup>a</sup>, Deokar Varsha <sup>a\*</sup>, Bhavthankar Jyoti <sup>a</sup>, Humbe Jayanti <sup>a</sup>, Nandkhedkar Vaishali <sup>a</sup> and Wagh Savita <sup>a</sup>

<sup>a</sup> Government Dental College and Hospital, Aurangabad, Maharashtra, India.

Author's contribution

This work was carried out in collaboration among all authors. All authors read and approved the final manuscript.

Article Information

**Open Peer Review History:** 

This journal follows the Advanced Open Peer Review policy. Identity of the Reviewers, Editor(s) and additional Reviewers, peer review comments, different versions of the manuscript, comments of the editors, etc are available here:

<a href="https://www.sdiarticle5.com/review-history/85864">https://www.sdiarticle5.com/review-history/85864</a>

Case Report

Received 12 February 2022 Accepted 22 April 2022 Published 30 April 2022

## **ABSTRACT**

Glandular odontogenic cyst (GOC) is rare locally aggressive lesion of jaw constituting 0.012% to 1.3% of all odontogenic cysts. It commonly occurs in mandible (70%) than maxilla (30%). It arises from rest of dental lamina. Cysts radiologically appear as unilocular or multilocular radiolucency with a well-defined corticated border which mimics dentigerous cyst and lateral periodontal cyst. Histopathologically intraepithelial microcysts, presence of hobnail cells, epithelial lining is of variable thickness with sometimes apocrine snouting are observed. Clinical and radiographic features are nonspecific, and to its similarities with other lesions, it can be misdiagnosed. Treatment modalities of GOC are curettage, enucleation or marsupialization depending on aggressiveness of lesion.

In this case series three cases of GOC have been reported of which two are in mandible and one is in maxilla. Diagnosis was confirmed by histopathology and immunohistochemistry (IHC) markers which were strongly positive for CK19 and negative for CK 18.

Keywords: Glandular odontogenic cyst; IHC; central mucoepidermoid carcinoma odontogenic cyst.

## 1. INTRODUCTION

GOC is rare odontogenic cyst first reported by Padayachee and van Wykassialo in 1987. Due to

presence of glandular tissue, they termed it as "Sialo odontogenic cyst." [1]. In 1988 Gardner et al termed it as glandular odontogenic cyst. In 1992 WHO categorized this entity under

<sup>\*</sup>Corresponding author: Email: varsha.deokar@gmail.com;

developmental odontogenic cyst [2]. High et al (1996) termed it as 'polymorphous odontogenic cyst [3]. Incidence rate of GOC ranges from 0.012% to 1.3% of all the jaw cysts and its prevalence is 0.17% [4].

Radiological finding revealed unilocular or multilocular radiolucencies with sclerotic borders which is non-specific and may mimic other cysts. Final diagnosis was confirmed on the histopathology [5].

Though GOC is rare, correct has clinical importance due to aggressiveness and high recurrence. Curettage and enucleation are the treatments for GOC but due to high recurrence marginal resection is preferred [1]. Aim of this report is to emphasize clinical, radiologic features Histopathological criteria for GOC with IHC characteristics.

# 2. CASE PRESENTATIONS

Table 1. Cases

Sr.	Entity	Case- 1	Case-2	Case-3
no.				
1	Clinical features (Figs. a and b)	51 yrs /Male Site - Posterior mandible E/O – bony hard swelling over left mandibular ramus I/O - firm swelling extending from distal of 37 to ramus of mandible	14 yrs / Female Site - Posterior mandible E/O - swelling over left body of mandible I/O - swelling extending from 34 to mesial of 36 with obliteration of buccal vestibule	21yrs Female E/O - diffuse swelling on right zygomatic region. I/O - labial swelling extending from distal of 11 to mesial of 13 and swelling in right anterior palatal region.
2	Radiological findings(Fig. c)	multilocular radiolucencies with well corticated borders extended from distal of 37 to mid ramus area.	unilocular radiolucency with well corticated borders in inter radicular area with 35 and 36	well defined radiolucency extending from 16 to 23 involving maxillary sinus with displacement of teeth
3	Histopathological findings(Fig. d)	Fulfilled all the major and two minor Kaplan criteria	Fulfilled all the major and two minor Kaplan criteria	Fulfilled all the major and two minor Kaplan criteria
4	IHC markers CK19 CK18	Positive Negative	Positive Negative	Positive Negative

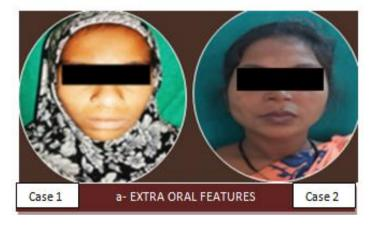

Fig. a

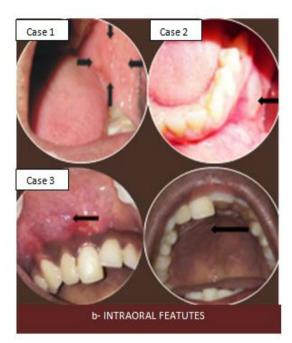

Fig. b

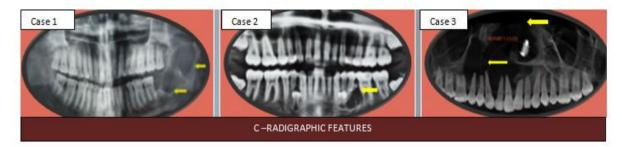

Fig. c

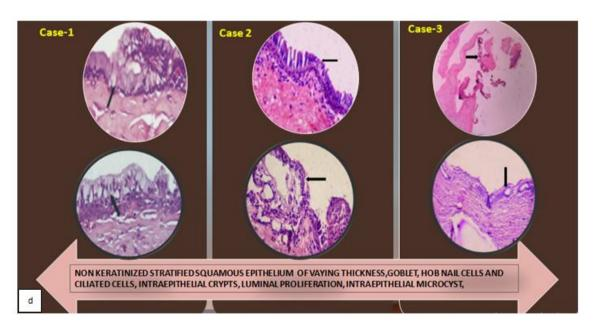

Fig. d

#### 3. DISCUSSION

GOC is considered to be a rare cyst, till date less than 300 cases have been described [3]. It mainly affects fifth and sixth decades of life [6]. In the present series affected age group is second to sixth decade. In the literature most of the GOCs have slight male predilection (57: 43) [7]. In this series we found two females and one male was affected. It has predominance for anterior mandible than maxilla. If seen in maxilla it is evident in anterior maxilla [8] Reported cases were two in posterior mandible and one in anterior maxilla.

The common clinical feature of GOC is an asymptomatic swelling [9]. In the series, extra oral and intraoral asymptomatic swelling were observed with displacement of teeth in one case.

Radiographically GOC may appear as a unilocular or multilocular radiolucent lesion with well-defined borders, root resorption and displacement of the teeth [1]. In this series similar findings were observed with radio opacity in one case.

Clinical and histopathological finding of GOC overlap with other cysts or tumors, like dentigerous cysts and radicular cysts, botryoid cysts, lateral periodontal cysts, and mucoepidermoid carcinoma. This may have negative impact on treatment and patient prognosis [6]. To overcome this, Kaplan et al (2005) has suggested histopathologically five major and four minor criteria and concluded that all the major criteria should be fulfilled for diagnosis and the minor ones may aid in the same [3]. They are as follows:

Table 2. Kaplan et al criteria (2005)

Major criteria			Minor criteria		
•	squamous epithelium lining lacking basal cell palisading	•	papillary proliferation of the lining epithelium		
•	focal luminal proliferation hob nail cells goblet cells with or without crypts lined by mucous producing cells	•	ciliated cells multi luminal/multicystic architecture clear / vacuolated cells in basal or spinous layers		
•	intraepithelial microcysts				

But Fowler et al. did not segregate the major and minor criteria for GOC but proposed ten distinguishing features, out of which seven features should be fulfilled for the diagnosis of GOC [3] they are as follows:

- Surface eosinophilic cuboidal cells, also called "hobnail cells"
- Intraepithelial microcysts or duct-like spaces
- Apocrine snouting of hobnail cells
- Clear or vacuolated cells
- Variable thickness of the cyst lining
- Papillary projections or "tufting" into the cyst lumen
- Mucous goblet cells
- Epithelial spheres or plaque-like thickenings
- Cilia on the surface of eosinophilic cuboidal cells
- Multiple compartments

In this case series all five major and two minor Histopathological Kaplan criteria and eight distinguishing features proposed by Fowler et al were fulfilled. Special stains like mucicarmine and periodic acid-schif (PAS) can be used for presence of mucin and mucous cells [9], we used PAS stain and mucicarmine for confirmation.

Histopathologically GOC should be differentiated from dentigerous cyst, lateral periodontal cyst (LPC) and I mucoepidermoid carcinoma [1].

Presence of intraepithelial duct like spaces lined with mucous cells, ciliated cells, glandular or pseudo glandular structures, microcysts or mucous pools in the epithelium differentiate GOC from LPC [10].

Presence of microcysts, focal luminal epithelial proliferation and clear cells differentiate GOC from dentigerous cyst [11].

Cuboidal cells, epithelial whorls, and intraepithelial and microcysts are not typical for central MEC which differentiate GOC from MEC. Immunohistochemical marker CK18 studies differentiate GOC from MEC [1]. The presence of MAML2 (mastermind-like 2) gene in low-grade central MEC may helpful to differentiate GOC from MEC [6].

By Immunohistochemical studies, Odontogenic nature of GOC can be confirmed by cytokeratin -7, 13, 14 and 19 [12]. In the series, all the cases were strongly positive for CK 19. GOC can be differentiated from Low grade Mucoepidermoid Carcinoma by Negative expression of CK 8 & 18 [13]. In the case series all the cases were negative for CK 18.

To assess the proliferate nature of the GOC IHC staining can be done using Ki-67, p53 [14].

Treatment of GOC includes curettage with and without peripheral osteotomy, enucleation or marsupialization [5]. GOC recurrence particularly associated with conservative surgical procedures, so adjunctive therapies peripheral osteotomy, cryotherapy, application of Carnoy's solution are involved [6]. Treatment of choice for one case was en bloc resection due to ramus involvement and two cases were treated with enucleation.

GOC has high recurrence rate (21 % to 55%,) this attribute to the aggressive nature of cyst [3] Three to seven years follow up is advisable [2] In our cases 2 years follow up was done, recurrence was not evident.

## 4. CONCLUSION

GOC is a diagnostic challenge to oral pathologist due to clinical and histopathological overlapping, So a careful clinical, radiological and histopathological evaluation must be carried out with IHC to ensure correct diagnosis and treatment.

#### ETHICAL APPROVAL

As per international standard or university standard written ethical approval has been collected and preserved by the author(s).

#### **CONSENT**

As per international standard or university standard, patients' written consent has been collected and preserved by the author(s).

#### **COMPETING INTERESTS**

Author has declared that no competing interests exist.

## **REFERENCES**

- Patil AA, Barpande SR, Bhavthankar JD, Mandale MS. Glandular Odontogenic Cyst Presenting as an Aggressive Multifocal Lesion: Case Report and Review of Literature. International Journal of Oral & Maxillofacial Pathology. 2014 Apr 1;5(2).
- 2. Rathod DB, Bhavthankar JD, Barpande SR. Glandular Odontogenic Cyst withan Odontome: An Unusual Association. JMSCR. 2014;2(7):1693-1705.
- Singh J, Singh S, Singh D, Chandra S, Fatima T, Kour M, Gupta N. Glandular Odontogenic-The Multifaceted Cyst of the Jaw: An Unusal Case Report. Archives of Clinical and Medical Case Reports. 2020;4(4):682-9.
- Venkateshwar G, Tamgadge S, Tamgadge A, Pereira T. Glandular odontogenic cyst: a case report in an asymptomatic patient. Journal of Experimental Therapeutics and Oncology. 2019 Dec 1;13:169-71.
- 5. Asha V, Baruah N, Jamadar S. Glandular odontogenic cyst: Report of a pediatric case in an uncommon location. Indian Journal of Case Reports. 2021 Jun 15:143-5.
- Martins-Chaves RR, Granucci M, Gomez RS, de Castro WH. Glandular Odontogenic Cyst—A Case Series. Journal of Oral and Maxillofacial Surgery. 2021 May 1;79(5):1062-8.
- Akiyama H, Hayashi K, Ikai A. Glandular odontogenic cyst: a case report and immunohistochemical study. International Journal of Oral and Maxillofacial Surgery. 2015 Oct 1:44:e184.
- 8. Tavargeri AK, Anehosur V, Niranjan KC, Nayyar A. Case report of a rare glandular odontogenic cyst in a child: A diagnostic dilemma. International journal of health sciences. 2019 May;13(3):53.
- Kadam VD, Changule GR, Choudhary SH, Gade LP. Glandular odontogenic cyst in a young Indian female: A rare case report with review of literature. Journal of Indian Academy of Oral Medicine and Radiology. 2020.
- Siponen M, Neville BW, Damm DD, Allen CM. Multifocal lateral periodontal cysts: a report of 4 cases and review of the

- literature. Oral Surgery, Oral Medicine, Oral Pathology, Oral Radiology, and Endodontology. 2011 Feb 1;111(2):225-33.
- Ferreira JC, Vêncio EF, de Sá RT, Gasperini G. Glandular odontogenic cyst in dentigerous relationship: an uncommon case report. Case reports in dentistry. 2019 Jul 4;2019.
- De Soussa SO, Cabezas NT, de Oliverira PT, de Araújo VC. Glandular odontogenic cyst: report of a case with cytokeratin expression. Oral Surg Oral Med Oral
- Pathol Oral Radiol Endod 1997;83(4):478–83
- Sadiq H, Mahajan A, Shaikh S. Cytokeratins in Glandular Odontogenic Cyst–An Immunohistochemical Study of 4 Cases. Annals of the Romanian Society for Cell Biology. 2021 May 15;25(6):892-6.
- 14. Li L, Singh P, Ping J, Li X. Glandular odontogenic cyst of posterior maxilla: A rare entity. Int J Case Rep Imag 2016; 7(4):254–260.

© 2022 Mandakini et al.; This is an Open Access article distributed under the terms of the Creative Commons Attribution License (http://creativecommons.org/licenses/by/4.0), which permits unrestricted use, distribution, and reproduction in any medium, provided the original work is properly cited.

Peer-review history:
The peer review history for this paper can be accessed here:
https://www.sdiarticle5.com/review-history/85864